SUPPLEMENTARY DATA

Figure S1. Study flowchart.

ICE, intracardiac echocardiography; TEE, transesophageal echocardiography; TEER, transcatheter edge-to-edge repair; TR, tricuspid regurgitation.



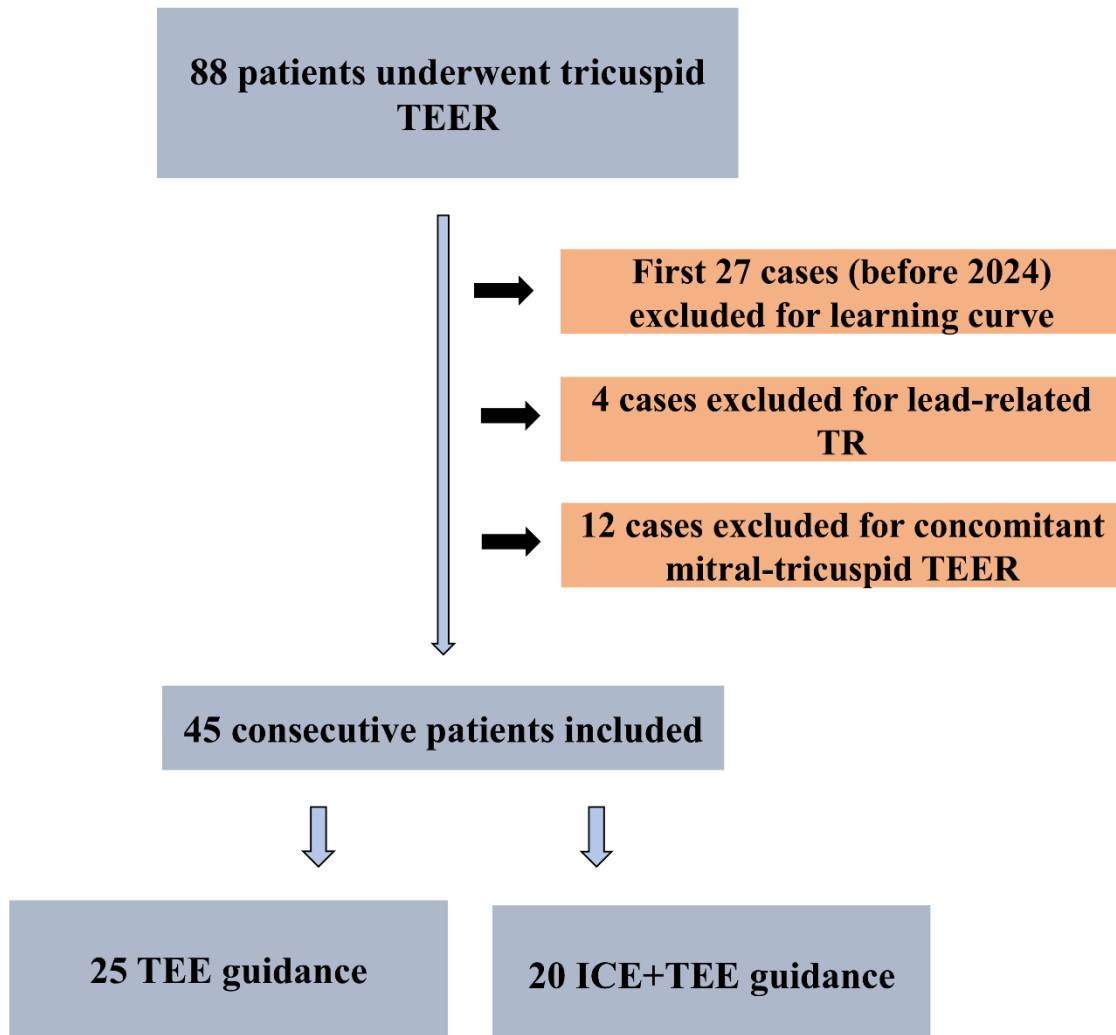

Supplementary videos. Videos including the still images presented in figure 1 and figure 2 of the main text.

Video S1: baseline TR assessed by ICE with 0° to 90° X-plane color mode.

Video S2: baseline 3-dimensional multiplane reconstruction of the tricuspid valve using ICE.

Video S3: clocking assessment before clip advancement into the right ventricle.

Video S4: leaflet insertion on the clip arms before gripper release, assessed by ICE.

Video S5: leaflet grasping after device closure, assessed by ICE.